



CASE REPORT / ПРИКАЗ БОЛЕСНИКА

Successful replantation after avulsion amputation of the thumb

Suzana Milutinović^{1,2}, Slađana Matić^{1,2}, Miloš Vučetić³¹University Clinical Center of Serbia, Clinic for Orthopedic Surgery and Traumatology, Belgrade, Serbia;²University of Belgrade, Faculty of Medicine, Belgrade, Serbia;³Banjica Institute for Orthopedic Surgery, Belgrade, Serbia**SUMMARY**

Introduction Degloving injuries to the fingers, especially the thumb, present a significant challenge for reconstructive surgeons. Several classifications have been proposed to assess the extent of injury. Latest approach is now that microsurgical repair is the method of choice in all types of ischemic injuries, including type III ring avulsion.

Case outline We present a case of a successful microvascular replantation of the thumb amputated by an avulsion mechanism caused by a drill in the 19-year-old male. The thumb was almost completely degloved about 2 cm distal to the metacarpophalangeal joint. According to the Urbaniak classification, it was a type III degree of injury (Kay type IV). Surgery was performed three hours after the injury. The ulnar digital artery was anastomosed end-to-end. Two dorsal veins were drained and anastomosed. After six months, the appearance of the replanted finger was aesthetically pleasing. The patient was followed up again 30 months after surgery. Grip strength measured with Jamar's dynamometer is 5% less compared to the uninjured hand. According to the total arc of motion scale, almost full range of motion was obtained in the metacarpophalangeal joint with full opposition and good grip. According to the Medical Research Council scale, the sensitive recovery has reached S3. The disabilities of the arm, shoulder and hand score is 0 point. This represents a complete and unlimited function even though the thumb is contracted in the interphalangeal joint.

Conclusion The patient returned to his previous workplace and he remains satisfied with the function of the replanted thumb for daily and work activities.

Keywords: avulsion amputation; replantation; hand

INTRODUCTION

Degloving injuries to the fingers, especially the thumb, present a significant challenge for reconstructive surgeons, as it is extremely difficult to revascularize the amputated finger and restore its function and appearance. Such injuries can range from soft tissue injury to complete amputation [1]. Several classifications have been proposed to assess the extent of injury. Urbaniak's [2] classification is widely accepted. According to this classification, type

I represents a circumferential laceration of the skin, without damage to the circulation. Type II represents incomplete annular avulsion, with impairment of arterial or venous blood flow and requires repair of the artery or vein, while type III represents complete avulsion. Urbaniak's classification later had two modifications. Kay et al. [3] expanded the classification into four categories and Sturzenegger et al. [4] proposed a modification based on the level of injury to the neurovascular elements [5, 6] (Figure 1).

Urbaniak Classification		
Class	Description	Treatment
Class I	Circulation adequate	Standard bone and soft tissue care
Class II	Circulation inadequate	Vessel repair
Class III	Complete degloving or complete amputation	Amputation

Kay, Wernitz and Wolff Classification		
Class	Description	Treatment
Class I	Circulation adequate	Standard bone and soft tissue repair
Class II	Arterial compromise only	Vessel repair
Class III	Inadequate circulation with bone, tendon, or nerve injury.	Amputation
Class IV	Complete degloving or complete amputation.	Amputation

Figure 1. Urbaniak and Kay classification

Received • Примљено:
September 8, 2024

Revised • Ревизија:
August 11, 2025

Accepted • Прихваћено:
August 12, 2025

Online first: August 20, 2025

Correspondence to:

Suzana MILUTINOVIĆ
Bohinjska 1
11000 Belgrade
Serbia
smilutinovic@yahoo.com



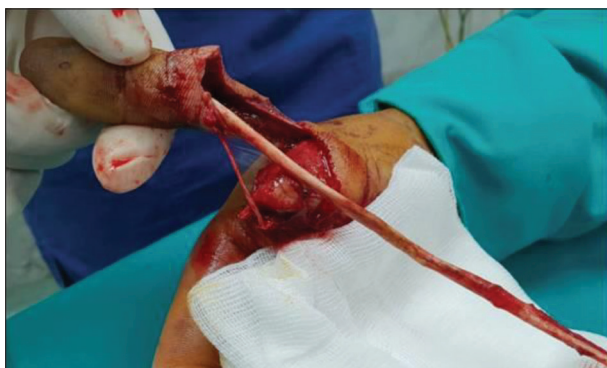

Figure 2. Finger injury

According to the referred classification, in type III avulsions, replantation is not indicated and some authors prefer primary amputation or ray resection [2, 3, 4]. On the other hand, type II is considered an absolute indication for microvascular repair, because almost complete function of the finger can be expected [5]. Latest approach is now that microsurgical repair is the method of choice in all types of ischemic injuries, including type III ring avulsion [7, 8, 9].

We present a case of a successful microvascular replantation of the thumb amputated by an avulsion mechanism caused by a drill.

CASE REPORT

A 19-year-old male, a mechanic by trade, injured his thumb while on the job when a drill caught his glove. The thumb was almost completely torn off, degloved about 2 cm distal to the metacarpophalangeal joint. According to



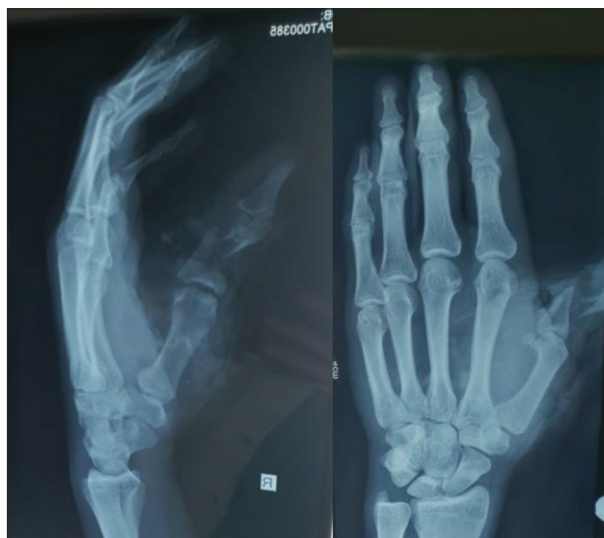

Figure 3. Preoperative X-ray scans of the affected hand and finger

the Urbaniak classification, it was a type III degree of injury (Kay type IV). The amputated part was in contact via a 3 mm wide skin flap and contained part of the proximal and the entire distal phalanx, skin, subcutaneous tissue, and nail. The long flexor of the thumb was completely torn from the forearm along with the muscular part. He had signs of a major soft tissue contusion. The proximal phalanx, tendons of the thumb and part of the thenar muscle were exposed. Both severed neurovascular pedicles were distended with significant elements of contusion (Figure 2). The proximal phalanx of the thumb had a comminuted fracture with a bony defect (Figure 3).

The surgery was performed three hours after the injury.

The operation was done under regional anesthesia. After copious irrigation, a careful excision of the contused edges of the wound was performed. Then the preparation of neurovascular structures was done under a microscope. It was decided to attempt microvascular reconstruction when the ulnar digital artery was observed to function well enough for successful microvascular anastomosis. The proximal phalanx was repositioned and fixed with two 1.5 mm Kirschner pins (Figure 4). The ulnar digital artery was anastomosed



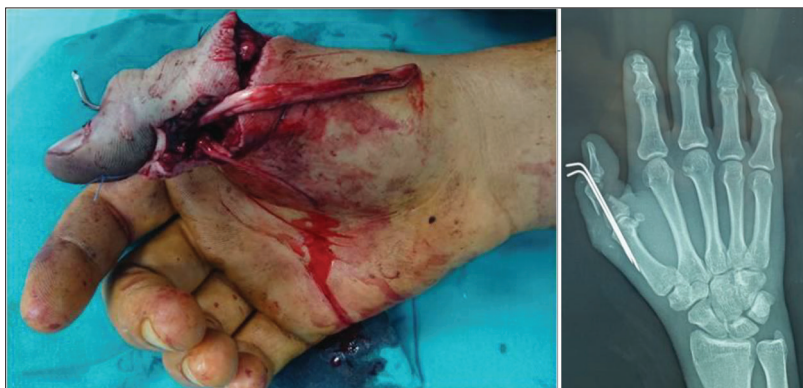

Figure 4. Finger and X-ray with K-needles



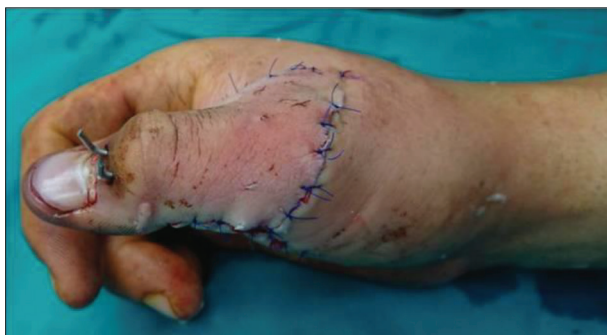

Figure 5. Finger immediately after surgery

end-to-end with a 9-0 nylon suture. After removing the microvascular clip, the replanted thumb received circulation. Two dorsal veins were drained and anastomosed with 10-0 nylon thread. The digital artery on the radial side had severe elements of tearing, so its reconstruction was not possible. Both digital nerves were sutured, but both were severely damaged and distended (Figure 5). The surgery took three hours, and the duration of ischemia was around five hours. After the operation, the patient was given anti-coagulant, antiplatelet, and triple antibiotic therapy, as well as antitetanus protection. Diuresis was monitored, blood counts were checked, and the circulation of the replanted



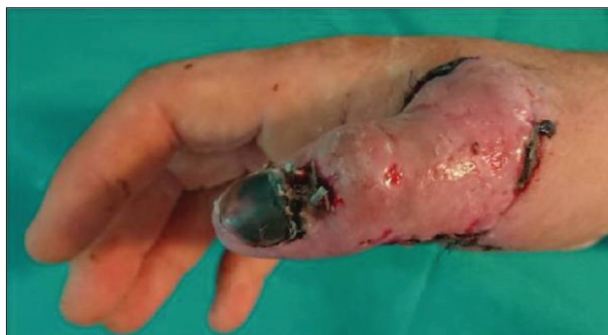

Figure 6. Thumb without K-needles



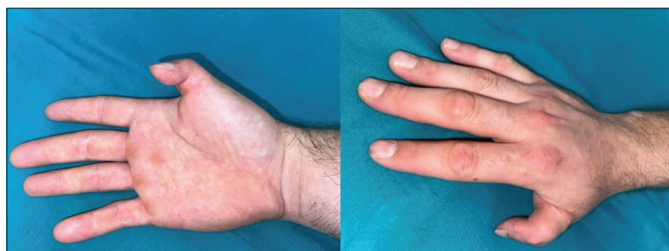

Figure 7. Final results

finger was observed frequently. The wound healed without infection. The sutures were removed after two weeks, and the patient was discharged from the hospital three weeks after surgery. The Kirschner pins were removed ten weeks after surgery (Figure 6). After six months, the appearance of the replanted finger was aesthetically pleasing.

The patient was followed up again 30 months after surgery.

The nail was growing, but the sensation in the thumb was poor. Grip strength measured with Jamar's dynamometer is 5% less compared to the uninjured hand.

The range of motion was measured according to the total arc of motion (TAM) scale and almost full range of motion was obtained in the metacarpophalangeal joint with full opposition and good grip. The interphalangeal joint remained contracted in the physiological position. The patient returned to his previous workplace and he remains satisfied with the function of the replanted thumb for daily and work activities. (Figure 7). According to the Medical Research Council scale, the sensitive recovery has reached S3. The disabilities of the arm, shoulder and hand score is 0 point. This represents a complete and unlimited function even though the thumb is contracted in the interphalangeal joint.

Ethics: All procedures performed in the studies were in accordance with the ethical standards of the institutional and national research committee and with the 1964 Helsinki Declaration and its later amendments or comparable ethical standards. Written consent to publish all shown material was obtained from the patient.

DISCUSSION

Avulsion amputations are most often caused by rotating machinery, transmission belts for transport or traction or

a ring when a classic ring avulsion occurs. Digital nerves and blood vessels are often severed beyond the level of the skin wound [10, 11, 12]. The amputated part usually has additional contusions, which can also damage the capillary network [13]. The microsurgeon must carefully assess the degree of soft tissue contusion and the degree of blood vessel damage [14]. The presented case is classified as a complete Urbaniak III or Kay IV amputation and as such is an indication for amputation according to earlier recommendations. According to the new standards, it is recommended that an arterial anastomosis is to be performed first, so that the surgeon can assess the ability of the repaired artery to supply blood to the finger. If the blood flow through the soft tissue is not satisfactory, it indicates that the blood vessel and capillary network have suffered severe injury. This order avoids long-term replantation attempts in futile cases [15, 16]. A method for identifying the dorsal veins is to look for a spot of bleeding or coagulum at the dorsal edge of the amputated part, after the arterial anastomoses have been completed. Venous bleeding suggests that satisfactory venous flow can be maintained after replantation. If no veins are found or the veins are too damaged to have adequate venous flow, a vein graft can be taken [17, 18]. Medical leeches can be used for venous congestion in the postoperative period [19]. In their work, Kurata et al. [20] showed that the artery is more important than the vein in final survival. Microvascular replantation of degloved fingers has functional and aesthetic advantages over alternative reconstructive techniques and the authors recommend that replantation efforts should be pursued. However, the probability of achieving successful replantation is much lower than with straight amputation and according to the authors, in 83% of cases patients with type III avulsion require additional surgery [21]. When vessel damage is such that an anastomosis is impossible, alternative reconstructive options are considered. One option is a vascularized skin flap of the first dorsal metacarpal artery arising from the radial artery just distal to the extensor pollicis longus tendon [22, 23]. Preservation of the thumb can also be achieved with a reverse radial skin flap from the forearm, which is "wrapped" around the completely degloved finger and thus a high-quality skin cover is obtained [24]. Another alternative method is the pedicled abdominal flap, but due to the patient's discomfort, the need for subsequent flap separation, the impossibility of elevating the injured hand and the length of time this method is more often used in complex injuries involving the entire hand [25, 26, 27]. Patients should be informed preoperatively about all options and that replantation may not be technically possible and all alternative methods of reconstruction should be considered during surgery.

Treatment results are good in type I and II injuries, but in type III injuries, where there is severe damage to neurovascular structures, successful replantation can be done in very rare cases. Other adequate solutions are resorted to in order to preserve the length of the finger.

Conflict of interest: None declared.

REFERENCES

- Jewett CA, Uppuganti S, Desai MJ. Avoiding ring avulsion injuries with silicone rings: a biomechanical study. *J Hand Surg.* 2021;46(11):1030–5. [DOI: 10.1016/j.jhsa.2021.02.025] [PMID: 34001410]
- Urbaniak JR, Evans JP, Bright DS. Microvascular management of ring avulsion injuries. *J Hand Surg Am.* 1981;6(1):25–30. [DOI: 10.1016/s0363-5023(81)80006-8] [PMID: 7204914]
- Kay S, Wentz J, Wolf TW. Ring avulsion injuries: classification and prognosis. *J Hand Surg Am.* 1989;14(2 Pt 1):204–13. [DOI: 10.1016/0363-5023(89)90008-7] [PMID: 2649544]
- Sturzenegger M, Buchler U, Frey HP. Ring avulsion injuries: improved indications for replantation. *Handchir Mikrochir Plast Chir.* 1988;20(5):255–8. [PMID: 3181823]
- Horn A, Freniere B, Sheng AY. A Case Report of Ring Avulsion Injury: Under-recognized for Its Unique Implications in Transfer. *Clin Pract Cases Emerg Med.* 2021;5(1):75–8. [DOI: 10.5811/cpcem.2020.11.49917] [PMID: 33560957]
- Van Handel AC, Pet MA. Fingertip replantation: technique details and evidence review. *Hand Clin.* 2021;37(1):53–65. [DOI: 10.1016/j.hcl.2020.09.006] [PMID: 33198918]
- Zhu Y, Currie L. Reimplantation of ring avulsion amputation of finger: intraoperative challenges and rehabilitation outcomes. *BMJ Case Reports.* 2021;14(10):e245994. [DOI: 10.1136/bcr-2021-245994] [PMID: 34667048]
- Gardiner S, Friebe TR, Bray J, Anadkat M, Nikkhah D. Practical techniques to ensure success in digital ring avulsion injuries. *Plast Reconstr Surg Glob Open.* 2021;9(8):e3771. [DOI: 10.1097/GOX.00000000000003771] [PMID: 34667701]
- Lupon E, Goutard M, Chaput B, Grolleau JL, Cetrulo CL, Laumonerie P, et al. The impact of microsurgery on the treatment of ring avulsion injuries. *Plast Reconstr Surg.* 2021;147(1):163e–65e. [DOI: 10.1097/PRS.00000000000007487] [PMID: 33027202]
- Paleu G, Perraudin T, Majchrzak A, Grigore M, Lupon E, Camuzard O. Vascularized posterior interosseous nerve graft for digital neurovascular bundle reconstruction. *Hand Surg Rehabil.* 2024;43(4):101761. [DOI: 10.1016/j.hansur.2024.101761] [PMID: 39128593]
- L Chouquet, Y Berkane, G Paleu, Gandolfi S, O Camuzard, E Lupon. Hand and wrist complete degloving: A case report and literature review. *Ann Chir Plast Esthet.* 2024;S0294-1260(24)00169-9. [DOI: 10.1016/j.anplas.2024.09.005] [PMID: 39448342]
- Horoz L, Çakmak MF. Leech therapy for the treatment of venous congestion in digital re-plants and revascularizations. *J Orthop Res Rehabil.* 2023;1(1):16–8. [DOI: 10.51271/JORR-0004]
- Abualadas H. Replantation of middle fingertip following complete Tamai Zone 2 amputation and eschar development: A clinical case report. *Int J Surg Case Rep.* 2025;126:110664. [DOI: 10.1016/j.ijscr.2024.110664] [PMID: 39612904]
- Zhou Z, Yu L, Meng F, Wen J, Xiao Y, Zhou B, et al. Replantation of multiple fingertip amputations using super microsurgery: A case report and literature review. *JPRAS Open.* 2024;40:245–52. [DOI: 10.1016/j.jpra.2024.03.008] [PMID: 38694441]
- Altam A, Obadiel Y, Alazaiza RS, Alshujaa MA, Alhajami F, Ahmed F, et al. Microsurgical Digits Replantation in Resource-Limited Setting: A Retrospective Study. *Open Access Emerg Med.* 2024;16:1–13. [DOI: 10.2147/OAEM.S443219] [PMID: 38192570]
- Hayashi K, Hattori Y, Chia DSY, Sakamoto S, Sonezaki S, Doi K. Fingertip replantation: surgical technique, tips, and tricks. *Plast Reconstr Surg.* 2024;153(1):168–71. [DOI: 10.1097/PRS.00000000000010521] [PMID: 37036316]
- Kobayashi K, Shinoura S, Nishimura K, Sugawara R. Selection bias in avoiding vein graft in replantation/revascularization may exist in distal and proximal amputations, respectively. *Plast Reconstr Surg Glob Open.* 2023;11(5):e4992. [DOI: 10.1097/GOX.0000000000004992] [PMID: 37235131]
- Bouz A, Liu Y, Yamaguchi KT, Friedrich JB. Closed ring avulsion injury with isolated arterial insufficiency. *J Hand Surg Glob Online.* 2021;3(6):356–9. [DOI: 10.1016/j.jhsg.2021.07.004] [PMID: 35415580]
- Toshinskiy S, Frees M, Hillard C. Predictors of leech therapy failure in revascularized and replanted digits. *J Hand Microsurg.* 2024;16(4):100080. [DOI: 10.1016/j.jham.2024.100080] [PMID: 39234374]
- Kurata T, O'Brien BM, Black MJ. Microvascular surgeries in degloving injuries: An experimental study. *Br J Plast Surg.* 1978;31(2):117–20. [DOI: 10.1016/s0007-1226(78)90058-9] [PMID: 346121]
- Yoon AP, Kane RL, Wang L, Wang L, Chung KC. Variation in surgeon proficiency scores and association with digit replantation outcomes. *JAMA Network Open.* 2021;4(10):e2128765. [DOI: 10.1001/jamanetworkopen.2021.28765] [PMID: 34698849]
- De TG, Sosa-Serrano AFJ, Zepeda-Mora A. First dorsal metacarpal artery flap for thumb reconstruction. *Cir Plast.* 2022;32(3):129–33. [DOI: 10.35366/108830]
- Zyluk A, Flicinski F. Outcomes of coverage of soft tissue defects in the thumb with a "kite flap". *Handchir Mikrochir Plast Chir.* 2023;55(1):47–52. [DOI: 10.1055/a-1862-8129] [PMID: 35853471]
- Hao R, Wang B, Wang H, Yang H, Huo Y. Repair of distal thumb degloving injury using combination of reverse dorsoradial flap of the thumb and middle finger proper digital arterial island flap. *J Orthop Surg Res.* 2020;15(1):417. [DOI: 10.1186/s13018-020-01940-y] [PMID: 32938492]
- Hidajat NN, Damayanthi ED, Akbar HF, Magetsari RMSN, Hidajat NN. Replantation using groin flap in thirty-four years old male with traumatic total degloving of little finger: A case report. *Int J Surg Case Rep.* 2023;108:108377. [DOI: 10.1016/j.ijscr.2023.108377] [PMID: 37352768]
- Manoukov Y, Beauchier-Landauer V, Sautet A, Teboul F, Thumser J, Cambon-Binder A. An ultra-thinned groin flap for reconstruction of complete digital ring avulsion injuries. *J Hand Surg (Eur Vol).* 2022;47(6):626–32. [DOI: 10.1177/17531934221078233] [PMID: 35107037]
- Wagner RD, Carr L, Netscher DT. Current indications for abdominal-based flaps in hand and forearm reconstruction. *Injury.* 2020;51(12):2916–21. [DOI: 10.1016/j.injury.2020.02.105] [PMID: 32151424]

Успешна реплантација након авулзионе ампутације прста

Сузана Милутиновић^{1,2}, Слађана Матић^{1,2}, Милош Вучетић³

¹Универзитетски клинички центар Србије, Клиника за ортопедску хирургију и трауматологију, Београд, Србија;

²Универзитет у Београду, Медицински факултет, Београд, Србија;

³Институт за ортопедску хирургију „Бањица“, Београд, Србија

САЖЕТАК

Увод *Degloving* повреде прстију, посебно палца, представљају значајан изазов за реконструктивног хирурга. Предложено је неколико класификација како би се проценио обим повреде.

Савремени ставови указују да је микрохируршка репарација метода избора код свих типова исхемијских повреда, укључујући и тип III *ring avulsion* повреда.

Приказ болесника Приказујемо случај успешне микроваскуларне реплантације ампутираног палца услед авулзионе повреде задобијене бушилицом. Деветнаестогодишњи мушкарац, механичар по занимању, задобио је повреду палца на радном месту када је бушилица закачила његову рукавицу. Палац је био скоро потпуно откинут, дегловиран, око 2 cm дистално од метакарпофалангеалног зглоба. Према Урбаниак класификацији радило се о повреди типа III (*Kay* тип IV). Пацијент је оперисан три сата након повреде. Улнарна дигитална артерија анастомозирана је *end-to-end* анастомозом. Након уклањања микроваскуларне клеме,

реплантирани палац је добио циркулацију. Дренирале су га две анастомозирани дорзалне вене. Након шест месеци изглед реплантираног прста био је естетски задовољавајући. Пацијент је дошао на контролу 30 месеци након операције. Снага стиска мерена Јамаровим динамометром износила је 5% мање у односу на неповређену руку. Обим покрета мерен је према скали *Total arc of motion* и добијен је скоро пун обим покрета у метакарпофалангеалном зглобу са потпуном опозицијом и добрим хватом. Према скали *MRC (Medical Research Council – Савет за медицинска истраживања)* сензитивни опоравак достигао је ниво S3. Скор на упитнику о инвалидитету руке, рамена и шаке (*DASH*) износио је 0 поена. Постигнута је одлична функција иако је палац остао у контрактури у интерфалангеалном зглобу.

Закључак Пацијент се вратио на претходно радно место и задовољан је функцијом реплантираног палца за свакодневне и радне активности.

Кључне речи: авулзиона ампутација; реплантација; шака