CASE REPORT / ПРИКАЗ БОЛЕСНИКА

Ileal leiomyosarcoma as a cause of small bowel obstruction

Jelena Pilipović-Grubor¹, Sanja Stojanović^{1,2}, Marija Grdinić¹, Mirjana Živojinov^{2,3}, Dejan Petrović⁴

¹University Clinical Center of Vojvodina, Center of Radiology, Novi Sad, Serbia;

²University of Novi Sad, Faculty of Medicine, Novi Sad, Serbia;

³University Clinical Center of Vojvodina, Center for Pathology and Histology, Novi Sad, Serbia;

⁴University Clinical Center of Vojvodina, Clinic for Abdominal and Endocrine Surgery, Novi Sad, Serbia

SUMMARY

Introduction Ileal leiomyosarcoma is unusual form of malignant gastrointestinal tumor. Often insidious in clinical presentation, it frequently presents a diagnostic challenge. Occasionally, a correct diagnosis is finally established due to an emergency situation.

The aim of this study was to present the role of magnetic enterography in determining the precise cause of small bowel dilation.

Case outline A 59-year-old female patient presented with small bowel obstruction. Erect abdominal radiograph identified the presence of small bowel obstruction and excluded pneumoperitoneum. A non-contrast computed tomography of the abdomen and pelvis noted transitional zone in the region of terminal ileum with collapsed bowel lumen distal to the transitional point, without determined underlying cause. Magnetic resonance enterography observed obstructive intraluminal soft-tissue mass with fatty component sized up to 4 cm in the terminal ileum, with mesenteric involvement. The abdominal surgeon revealed ileal intraluminal tumor which affected the locoregional mesentery and serosa of the adjacent bowel. Histological and immunohistochemical analysis confirmed the diagnosis of ileal leiomyosarcoma with involvement of wall serosa and mesenteric fat tissue.

Conclusion Magnetic resonance enterography is a reliable diagnostic tool for detection and diagnosis of malignant small bowel tumors. Sometimes, tumors manifest clinically as bowel obstruction. Surgical treatment is necessary, while histology and immunohistochemistry are crucial to confirm the diagnosis of small bowel leiomyosarcoma.

Keywords: leiomyosarcoma; small bowel malignant tumor; magnetic resonance enterography

INTRODUCTION

Malignant tumors of the small bowel account for less than 5% of all gastrointestinal malignancies. Sarcomas account for only 1.2% of small bowel malignancies, with leiomyosarcoma as the most common subtype [1, 2]. Primary leiomyosarcomas of the gastrointestinal tract are uncommon. Thus, the World Health Organization cannot provide their current demographic or clinical features [1, 3]. They are often diagnosed incidentally during abdominal pain investigation. Magnetic resonance enterography (MRE) is a non-invasive cross-sectional technique with higher spatial resolution than computed tomography and thus, it enables better visualization of the intestinal wall and accurate characterization of the small bowel neoplasms and extraenteric extent of the disease [4].

CASE REPORT

A 59-year-old female patient presented to the Emergency Department with complaints of acute supraumbilical abdominal pain, nausea and vomiting. She also noticed loss of appetite and abdominal bloating. The symptoms had lasted for four days. She had had occasional vague abdominal pain with diarrhea for two months. She underwent pelvic surgery due to endometrial cancer and received complete pelvic radiation therapy 30-years ago. Tumor markers for ovarian cancer were elevated for four years.

The patient underwent ultrasonographic evaluation, which revealed dilated lumen of the small bowel. There were no signs of abdominal mass on palpation. Erect native abdominal radiography showed features of small bowel obstruction, without pneumoperitoneum. The hemogram was normal. Abdominal and pelvic computed tomography was performed without contrast administration due to an allergy to iodine. Dilatation of the ileum and jejunum was noted, with transitional zone in the region of terminal ileum, but without identification of the cause of obstruction. Lumen of the dilatated small bowel was approximately 35 mm. Lumen of the ileum distal to the transitional point was collapsed. The patient was administered to Clinic for Abdominal and Endocrine Surgery. After admission, the conservative treatment was attempted by placing a nasogastric tube, parenteral administration of antispasmodics



September 20, 2022 Revised • Ревизија: May 28, 2023 Accepted • Прихваћено: June 2, 2023 Online first: July 3, 2023

Correspondence to:

Jelena PILIPOVIĆ-GRUBOR University Clinical Center of Vojvodina Center of Radiology Hajduk Veljkova 1–4 Novi Sad Serbia **jelkepilip@gmail.com**



and analgesics, but without clinical improvement. The next day, after revision of the entire medical documentation, with the consent of the attending abdominal surgeon, radiologist decided to perform an MRE examination with reduced volume of luminal contrast agent. MRE with diffusion weighted imaging and application of intravenous contrast agent was performed. Mechanical obstruction of the small bowel was confirmed. Also, oval polypoid obstructive intraluminal soft mass in terminal ileum, diameter up to 4 cm, with partially indistinct contours and eccentric thickening of the intestinal wall was observed. The lesion had moderate T2W signal hyperintensity, with internal fat component depicted on dual sequence and restriction of diffusion. After administration of intravenous

Figure 1. Magnetic resonance enterography demonstrates intraluminal ileal leiomyosarcoma presenting as moderate T2W hyperintensity (A - coronal image, red and green arrow) with intense heterogeneous

enhancement (B - axial image) and mesenteric involvement (C - axial

image, red arrow)

dilatated bowel lumen proximal to the transitional point (red arrow), collapsed bowel lumen distal to the transitional point (green arrow) and intraluminal fat-containing component in the ileum in the transitional zone

Figure 3. Intraoperative view of locally advanced stenotic tumor of the ileum (green arrows) with involvement of the adjacent small bowel (vellow arrows)

contrast agent, the lesion showed intense heterogeneous enhancement. Mesenteric involvement was present, with pronounced vascular structures and altered morphology of lymph nodes, without metastases in other organs (Figure 1). Initial non-contrast computed tomography images were reviewed, revealing intraluminal fat-containing component in the ileum in the transitional zone, which was initially thought to be the intraluminal content (Figure 2).

After surgical board, the patient was scheduled for open laparotomy. The surgery revealed the presence of a locally advanced stenotic tumor of the ileum with involvement of the adjacent small bowel (Figure 3). Partial small bowel resection with latero-lateral ileo-ileal anastomosis was performed.

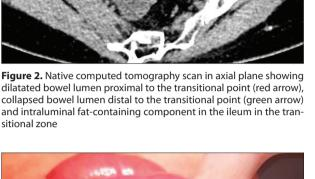

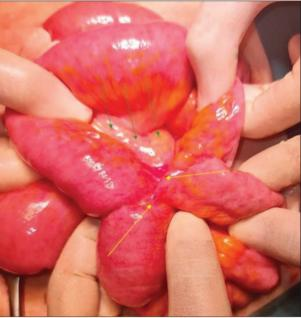

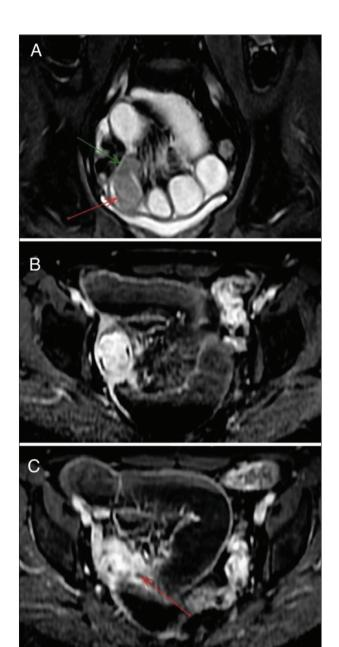

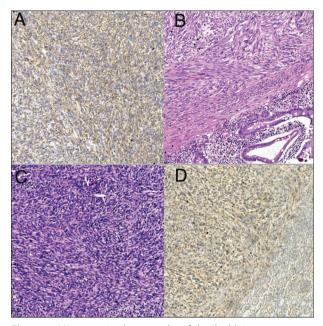

Figure 4. Microscopic photographs of the ileal leiomyosarcoma; A – Desmin immunostain, 10×10 ; B – HE, 10×10 ; C – HE, 10×10 ; D – SMA, 10×10

The tumor nodule was 5×3 cm in size. Histopathological examination showed that tissue of tumor was made up of spindle cells partly in a palisade arrangement, elongated vascular hyperchromic nuclei, and medium abundant acidophilic cytoplasm. Multinucleated tumor cells were focally present. Immunohistochemical analyses showed actin and desmin positive reactivity, CD117, CD34, DOG 1, and S100 negativity. Histological and immunohistochemical analysis were consisted with definitive diagnosis of leiomyosarcoma of ileum with involvement of intestinal serosa and locoregional fat tissue (Figures 4 and 5).

Decision of the Ethics Committee of the University Clinical Center of Vojvodina is as follows: Consent is given to carry out research in order to produce a scientific paper entitled "Ileoal leiomyiosarcoma as a cause of small bowel obstruction", at the request of Dr Jelena Pilipović-Grubor.

DISCUSSION

Leiomyosarcomas are aggressive mesenchymal malignant tumors. The median overall survival for intestinal leiomyosarcoma is about one year, while a five-year survival rate ranges from 5% to 27%, in patients with tumors over 5 cm in diameter [5]. The fact that only 26 cases of leiomyosarcoma have been published to date shows how uncommon these tumors are [2]. Most commonly they occur in the retroperitoneal space, uterus, vascular wall, and soft tissue. Within the gastrointestinal tract, the small bowel is the most common site of presentation, of which 32% of cases occurs in the jejunum and 25% in the ileum [6].

Clinically, the small bowel malignant neoplasms are often asymptomatic in the early stages. This may delay the final diagnosis of this disease, which already has poor prognosis [3]. It typically affects middle-aged patients, with

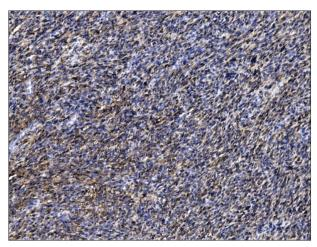

Figure 5. Microscopic photography of the ileal leiomyosarcoma. H caldesmon, 10×10

a mean age of 50 years [7]. As in our case, most patients have non-specific clinical symptoms, such as recurrent vague abdominal pain (usually treated with a muscle relaxant and a probiotic for a period of time) [2, 8]. These are the main complaints when the small bowel tumors are small in size. Respectively, while intraluminal small bowel neoplasms are smaller than 5 cm, they are usually detected incidentally, during a clinical and radiological examination or follow-up of other diseases and conditions associated with the abdomen and pelvis. However, when they are large, they can manifest with anemia, hemorrhage and acute abdominal pain, but often with metastases [9].

Leiomyosarcomas of the small bowel grow slowly, predominantly extraluminally. Conversely, in our patient it grew primarily intraluminally, which makes our case even more rare. At a certain moment, along with other clinical symptoms and signs, they develop bowel subocclusion. What further complicates and delays the diagnosis are recurrent subocclusions, which are manifested by acute abdominal pain. Subocclusions occur and resolve spontaneously many times. It is highly likely that this is exactly what was happening to our patient for two months. Recurrent subocclusions are clinically manifested by chronic cramping abdominal pain that often disappears after application of conservative therapy, but should always raise suspicion of an intestinal tumor, especially in elderly patients [10].

Conventional computed tomography is the imaging modality routinely used in bowel obstruction, as initial test (after ultrasonographic evaluation and abdominal radiography), but it has limited specificity. Although it has high diagnostic accuracy in the identification of high-grade small bowel obstructions, it is unreliable in the identification of low-grade small bowel obstructions [11]. However, the conventional computed tomography examination provides significant information about the location where small bowel caliber changes from normal to abnormal (collapsed). Computed tomography can evaluate associated complications, locoregional changes, as well as other organs. In the presented case, intravenous contrast medium was not administered due to an allergy to iodine. This precluded the detection of an intraluminal small bowel neoplasm.

The ability of radiological cross-sectional techniques (computed tomography and magnetic resonance) in detection and evaluating the small bowel neoplasm has significantly increased with introduction of luminal contrast agents [11]. The most commonly used enteral contrast agent in MRE is biphasic contrast, which cause high signal intensity on T2 weighted images and low signal intensity on T1 weighted images [4]. To achieve optimal small bowel distension, which is crucial for the correct evaluation of the bowel wall, a volume of 1350-1500 ml is adequate in most cases [12]. In patients who have had a small bowel resection or have subacute and low-grade small bowel obstruction, as our patient, a volume of enteral contrast is reduced [13]. MRE imaging provides more detailed morphologic information compared to a computed tomography scan. Additionally, dynamic CINE magnetic resonance imaging provides functional data about motility of the small bowel [4].

Magnetic resonance finding of intestinal leiomyosarcoma can be extraluminal or rarely intraluminal heterogeneous signal intensity mass on T2 weighted images with partially indistinct contours and eccentric thickening of the intestinal wall. On fat suppressed T2 weighted images, there is usually an irregular zone of low signal intensity within the leiomyosarcomas duo to the presence of a lipid component in the tumor. On postcontrast images, after injection of gadolinium-based contrast agent, leiomyosarcomas show heterogeneous moderate enhancement. Often, as in other malignant tumors of the small bowel, there are already changes in locoregional fat tissue, with pronounced vascular structures and altered morphology of lymph nodes. The addition of diffusion weighted sequence to MRE improves sensitivity for small bowel disease, especially in the detection of malignant tumors which have diffusion weighted imaging hyperintense signal, as a consequence of hypercellularity. In addition to allowing the identification of a malignant tumor of the small bowel, MRE provides enough data to accurately determine the stage of the disease [4, 13].

Ileal leiomyosarcoma is an unusual cause of small bowel obstruction in adults. MRE is a highly sensitive diagnostic procedures for detection and assessment the mesenchymal malignant tumors of small bowel, their involvement of local invasion and extraintestinal structures.

Conflict of interest: None declared.

REFERENCES

- Luis J, Ejtehadi F, Howlett DC, Donnellan IM. Leiomyosarcoma of the small bowel: Report of a case and review of the literature. Int J Surg Case Rep. 2015;6C:51–4. [DOI: 10.1016/j.ijscr.2014.11.009] [PMID: 25506852]
- Abbasi KA. Lower extremity varicose veins: an unusual presentation of small bowel leiomyosarcoma. Gastrointest Tumors. 2022;9(1):1–4. [DOI: 10.1159/000520802] [PMID: 35528748]
- Aggarwal G, Sharma S, Zheng M, Reid MD, Crosby JH, Chamberlain SM, et al. Primary leiomyosarcomas of the gastrointestinal tract in the postgastrointestinal stromal tumor era. Ann Diagn Pathol. 2012;16(6):532–40. [DOI: 10.1016/j.anndiagpath.2012.07.005] [PMID: 22917807]
- Khatri G, Coleman J, Leyendecker JR. Magnetic resonance enterography for inflammatory and noninflammatory conditions of the small bowel. Radiol Clin North Am. 2018;56(5):671–89. [DOI: 10.1016/j.rcl.2018.04.003] [PMID: 30119767]
- Guzel T, Mech K, Mazurkiewicz M, Dąbrowski B, Lech G, Chaber A, et al. A very rare case of a small bowel leiomyosarcoma leading to ileocaecal intussusception treated with a laparoscopic resection: a case report and a literature review. World J Surg Oncol. 2016;14(1):48. [DOI: 10.1186/s12957-016-0798-4] [PMID: 26911738]
- Bouassida M, Beji H, Chtourou MF, Nechi S, Chaabane A, Touinsi H. Leiomyosarcoma of the small bowel: a case report and literature review. Int J Surg Case Rep. 2022;97:107456. [DOI: 10.1016/j.ijscr.2022.107456] [PMID: 35907299]

- Massaras D, Kontis E, Stamatis K, Zampeli E, Myoteri D, Primetis E, et al. Primary leiomyosarcoma of the colon with synchronous liver metastasis. Rare Tumors. 2022;14:20363613221080549. [DOI: 10.1177/20363613221080549] [PMID: 35360880]
- Štor Z, Hanžel J. Ileal leiomyosarcoma presenting with intussusception. J Surg Case Rep. 2019;2019(2):rjz052. [DOI: 10.1093/jscr/rjz052] [PMID: 30800281]
- Maglinte DD, Lappas JC, Sandrasegaran K. Malignant tumors of the small-bowel. In: Gore R, Levine M, editors. Textbook of gastrointestinal radiology. 3th ed. Philadelphia, PA: Saunders Elsevier; 2008. p. 853–69.
- Yamamoto H, Handa M, Tobo T, Setsu N, Fujita K, Oshiro Y, et al. Clinicopathological features of primary leiomyosarcoma of the gastrointestinal tract following recognition of gastrointestinal stromal tumours. Histopathology. 2013;63(2):194–207. [DOI: 10.1111/his.12159] [PMID: 23763337]
- Rondonotti E, Koulaouzidis A, Georgiou J, Pennazio M. Small bowel tumours: update in diagnosis and management. Curr Opin Gastroenterol. 2018;34(3):159–64.
 [DOI: 10.1097/MOG.0000000000000428] [PMID: 29438117]
- Masselli G. Magnetic resonance enterography. In: Gore R, Levine M, editors. Textbook of gastrointestinal radiology. 5th ed. Amsterdam: Elsevier - Health Sciences Division; 2021. p. 373–9.
- Cronin CG, Lohan DG, Browne AM, Alhajeri AN, Roche C, Murphy JM. MR enterography in the evaluation of small bowel dilation. Clin Radiol. 2009;64(10):1026–34. [DOI: 10.1016/j. crad.2009.05.007] [PMID: 19748009]

Леомиосарком илеума као узрок опструкције танког црева

Јелена Пилиповић-Грубор¹, Сања Стојановић^{1,2}, Марија Грдинић¹, Мирјана Живојинов^{2,3}, Дејан Петровић⁴

¹Универзитетски клинички центар Војводине, Центар за радиологију, Нови Сад, Србија;

²Универзитет у Новом Саду, Медицински факултет, Нови Сад, Србија;

³Универзитетски клинички центар Војводине, Центар за патологију и хистологију, Нови Сад, Србија;

4Универзитетски клинички центар Војводине, Клиника за абдоминалну и ендокрину хирургију, Нови Сад, Србија

САЖЕТАК

Увод Леомиосарком илеума није чест облик малигног тумора гастроинтестиналног тракта. Због подмукле клиничке слике неретко представља дијагностички проблем. Понекад се права дијагноза постави тек када дође до ургентног стања.

Циљ овог рада је да се представи улога магнетнорезонантне ентерографије у одређивању тачног узрока настанка проширења лумена танког црева.

Приказ болесника Приказујемо случај болеснице старости 59 година са клиничком сликом опструкције танког црева. Нативни рендгенски снимак абдомена у стајању утврдио је постојање опструкције танког црева, без пнеумоперитонеума. Нативни преглед абдомена и мале карлице на компјутеризованој томографији без контраста приказао је транзиторну зону у регији терминалног илеума са колабираним луменом илеума дистално од места транзиторне тачке, без детерминисања правог узрока. Магнетнорезонантна ентерографија је открила постојање опструктивне интралуминалне мекоткивне промене у терминалном илеуму, величине око 4 *ст*, која садржи липидну компоненту и захвата околни мезентеријум. Абдоминални хирург је установио постојање тумора дисталног илеума са захватањем локорегионалног мезентеријума и серозе околних црева. Хистолошком и имунохистохемијском анализом потврђена је дијагноза леомиосаркома илеума уз инфилтрацију серозе зида и мезентеријалног масног ткива.

Закључак Магнетнорезонантна ентерографија је поуздана дијагностичка метода за откривање и карактеризацију малигних тумора танког црева. Понекад се тумори приказују клиничком сликом опструкције црева. Хируршко лечење је неопходно, док су хистологија и имунохистохемија пресудни за постављање дијагнозе леомиосаркома танког црева.

Кључне речи: леомиосарком; малигни тумори танког црева; магнетнорезонантна ентерографија