# CASE REPORT / ПРИКАЗ БОЛЕСНИКА

# Cholecystoduodenal fistula and gallstone ileus – diagnosis and surgical treatment

Džemail S. Detanac<sup>1</sup>, Dženana Detanac<sup>1</sup>, Krstina Doklestić<sup>2,3</sup>, Džemil Bihorac<sup>1</sup>, Safet Muratović<sup>1</sup>

<sup>1</sup>Novi Pazar General Hospital, Novi Pazar, Serbia;

<sup>2</sup>University Clinical Center of Serbia, Clinic for Emergency Surgery, Belgrade, Serbia;

<sup>3</sup>University of Belgrade, Faculty of Medicine, Belgrade, Serbia

#### **SUMMARY**

**Introduction** Gallstone ileus is a complete or partial mechanical bowel obstruction due to gallstone impaction in the bowel lumen and most commonly occurs after stones migrate through the cholecystoenteric fistula.

**Case outline** We present a patient with signs of gallstone ileus after stone migration through the chole-cystoduodenal fistula into the duodenum with hematemesis as the first symptom. Conservative treatment had been started, to which the patient initially responded well. On the eighth day from the onset of the disease, the condition worsened. Signs of the Rigler triad were identified on computed tomography and magnetic resonance imaging of the abdomen. Enterolithotomy was successfully performed by the open surgical method. Postoperative recovery was orderly, without any biliary problems.

**Conclusion** Physical examination, upper endoscopy, and radiological diagnostic procedures are complementary and necessary in monitoring the dynamics of stone movement and deciding on when to perform surgery.

**Keywords:** gallstone ileus; cholecystoduodenal fistula; computed tomography; magnetic resonance imaging; surgery

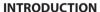

Gallstones are a severe health problem and can be found in 10-15% of the adult population [1]. Most patients are asymptomatic, but complications can be serious and lead to acute cholecystitis, choledocholithiasis, pancreatitis, and gallstone ileus. Of all patients with gallstones, gallstone ileus occurs in 0.3-0.5% and represents 1-4% of all mechanical small bowel obstructions. Statistics show that it is more common in the elderly (over 60 years old) and women. Factors that can lead to gallstone ileus are long-standing cholelithiasis and recurrent episodes of acute cholecystitis [2]. It most often occurs as a result of stone migration through the resulting fistula between the gallbladder and the adhered portion of the gastrointestinal tract. Due to anatomical features, cholecystoduodenal fistula is the most common, but those with stomach, small, and large intestine have also been reported [3]. Nevertheless, mortality remains high (12-27%), probably because of nonspecific symptoms that lead to high misdiagnosis rates and delayed discovery [2]. We present a case of gallstone ileus, the applied diagnostic procedures, as well as the operative method.

# **CASE REPORT**

A 70-year-old male was admitted to the Department of Surgery, Novi Pazar General

Hospital, with mild pain in the epigastrium after he vomited contents the color of black coffee, with fresh traces of blood. The pain started two hours before the admission to the hospital. Comorbidities included chronic calculous gallbladder, hypertension, and diabetes, with a BMI of 30.1 kg/m<sup>2</sup>. On admission, the patient was normotensive, without signs of melena, with laboratory parameters in the normal respective ranges, with hematemesis on the nasogastric tube. On the performed native radiography of the abdomen, the patient was without pathological changes. He had normal laboratory values. Initial esophagogastroduodenoscopy (EGD) showed the presence of ulcers on the D2 duodenum without signs of active bleeding but indicating erosive gastritis and biliary reflux. Conservative treatment was initiated (protonpump inhibitors, fluids, and other symptomatic therapy). The patient responded well to the therapy, and was discharged for home treatment on the fourth day of hospitalization, due to the reduced capacity of hospital beds in the non-COVID part of the hospital and the large influx of COVID-19-positive patients.

On the eighth day after the onset of the disease, the patient was admitted to a Gastroenterology Department of the Novi Pazar General Hospital due to nausea, emesis, and severe pain in the epigastrium and periumbilical. The radiograph showed no signs of pneumoperitoneum and hydroaerial levels. Abdominal ultrasound (US) showed collapsed gallbladder with suspected intraluminal gas and pneumobilia



Received • Примљено:

December 22, 2021

**Revised • Ревизија:** July 18, 2022

**Accepted • Прихваћено:** July 24, 2022

Online first: August 4, 2022

# Correspondence to:

Džemail S. DETANAC Sutjeska BB/AD/3/44 36300 Novi Pazar Serbia

dzemail.detanac@gmail.com

700 Detanac S. Dž. Et al.

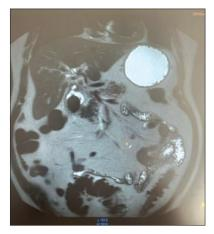

**Figure 1.** Magnetic resonance imaging – gall-stone in the duodenum

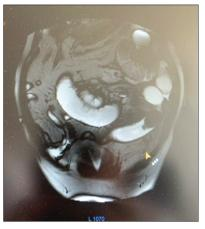

**Figure 2.** Magnetic resonance imaging – gall-stone in the ileum

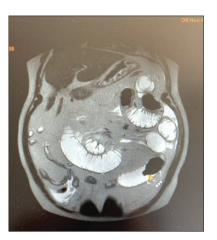

**Figure 3.** Magnetic resonance imaging – gall-stone in the ileum

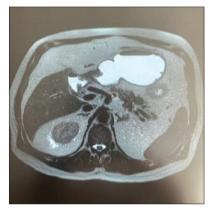

**Figure 4.** Magnetic resonance imaging – collapsed gallbladder

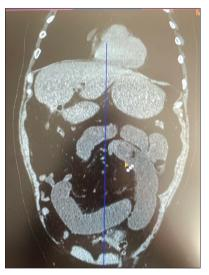

**Figure 5.** Abdominal computed tomography – gallstone in the ileum

congestion of the small intestine and signs of ileus (Figures 2-5). Surgery was scheduled and the patient was transferred to the surgery department of the General Hospital in Novi Pazar. After preoperative preparation, we opted for an open surgical approach. Under general anesthesia, the midline laparotomy incision was made. The gallbladder was identified without the possibility of safely identifying the contents of Calot's triangle. The calculus was identified in the lumen of the distal ileum, 60 cm from the ileocecal valve. Enterotomy was performed with calculus extraction. The patient was discharged on the seventh postoperative day without postoperative morbidity. Postoperatively, the

patient was monitored for nine months, without signs of complication.

We obtained verbal and written informed consent of the patients to publish the case report. This article was planned in compliance with the Patient Rights Directive and ethical rules by considering the principles of the Declaration of Helsinki.

in the biliary tree, no free fluid in the abdominal cavity. EGD was performed and cholecystoduodenal fistula was verified, with calculus in the duodenal lumen, with no signs of bleeding. Both EGDs were performed by the same gastroenterologist. The general condition of the patient was good, with no vomiting. At the first abdominal computed tomography (CT) examination, after the calculus in the gallbladder known to the patient could not be visualized by abdominal US, the gallbladder was found to be contracted, fibrously altered, and without a lumen, and something resembling a calculus was seen in the D2 duodenum. As an additional diagnosis, since CT is insufficient in the visualization of cholesterol calculus, a rapid magnetic resonance imaging (MRI) examination of the abdomen without contrast was performed in the sagittal, coronal and transverse planes in T1W and T2W sequences where a calculus about 50 mm in diameter was observed in the D2 duodenum (Figure 1). Since the general condition of the patient was good, we decided to observe the patient and follow the calculus migration. Next day, abdominal MRI examination was observed again according to the same protocols, when we found migration, of previously seen, calculus in the distal part of the ileum and

## DISCUSSION

Gallstone ileus does not present with unique symptoms, making diagnosis difficult. It most often occurs as a result of chronic cholecystitis. Inflammation of the gallbladder and surrounding structures leads to adhesions, which in recurrent attacks of infection, due to the pressure of the stone on the wall of the gallbladder, leads to ischemia and the creation of a fistula between the gallbladder and the digestive tube, and the migration of the stone into the digestive tract and its further pathways [3, 4]. The most common type of fistula is the cholecystoduodenal one (up to 70%), while less common are cholecystojejunal, cholecystogastric, and cholecystocolonic fistulae. The stone can

reach the digestive tract through the ampulla of Vater or by iatrogenic transmission (during ERCP or a cholecystectomy), thus leading to intestinal obstruction [5].

More than two-thirds of intraluminal stones will pass spontaneously and be eliminated by stool, while those larger than 2.5 cm pose a risk of intestinal obstruction [6]. The presence of intestinal adhesion, tumor changes, Crohn's disease, etc. can reduce the intestinal lumen and increase the risk of mechanical obstruction.

Gallstone ileus is a geriatric disease because it is most common in the elderly, and since gallstones are more common in women, gallstone ileus is slightly more common in women [5, 7]. As a result of untreated biliary-enteric fistula with cholelithiasis, the literature reports an estimated risk of recurrent gallstone ileus of 5-8% [7].

The symptoms of gallstone ileus are not specific. Physical examination may be nonspecific and completely orderly if the obstruction is not present at the time of the examination. Data from the literature show that patients usually appear four to eight days after the beginning of the disease, most often with signs of nausea, vomiting, abdominal pain, constipation. Only 10–30% of patients with gallstone ileus have symptoms of acute cholecystitis. Partial obstruction or distal migration of the gallstone may be the cause of not reporting to the physician in time [5, 8].

All diagnostic radiological procedures have their place in the diagnosis of gallstone ileus. Plain abdominal radiograph is a quick and easy procedure that works in 40–70% of cases [9]. In order to notice the stone in the lumen of the digestive tract, it must have a high level of calcium. The presence of two signs of Rigler's triad (pneumobilia, ectopic gallstone, and intestinal obstruction) is pathognomonic in up to 50% of cases, but sometimes it is identified only in retrospective observation [4, 5, 8].

US is a highly sensitive diagnostic method for gallstone ileus, and in combination with radiography it is accurate up to 74% [4, 5]. CT has a sensitivity of up to 93% [10, 11].

Our case was an older man whose first symptoms were hematemesis and epigastric pain without signs of ileus and peritoneal irritation. Since duodenal ulcer and erosive gastritis were seen on the initial EGD, and the radiographs

were normal, there was no indication for additional diagnostics, and conservative treatment was continued, to which the patient responded well. During the second hospitalization, due to recurrence of symptoms, the second EGD was performed and cholecystoduodenal fistula was verified, with calculus in the duodenal lumen (calculus was not seen on the first EGD), with no signs of bleeding. Additional CT and MRI scans were performed and confirmed a stone in the duodenum. The good general condition of the patient allowed further monitoring of the dynamics of stone movement, and the MRI showed a calculus in the lumen of the small intestine as the cause of intestinal obstruction. Gallstone ileus management is surgical, but there is no consensus as to which of the different surgical techniques is the procedure of choice. The surgical approach can be as follows: a) one-stage procedure - enterolithotomy or enterolithotomy with cholecystectomy and fistula closure; b) two-stage procedure enterolithotomy with cholecystectomy in the second act. Surgical approaches for managing the gallbladder and cholecystoenteric fistulas remain debated due to worse postoperative outcomes compared to enterolithotomy alone. Spontaneous closures of cholecystoenteric fistula were reported leading to a reduction in the need for surgical intervention in the second stage [4, 12, 13, 14]. Our surgical approach was enterolithotomy alone because surgical management of the gallbladder and cholecystoenteric fistula in high-risk patient was difficult due to severe adhesions and no possibility of safely identifying the contents of Calot's triangle. Postoperatively, the patient was monitored for nine months, with no signs of complications.

In conclusion, gallstone ileus is an infrequent complication of gallstone disease, whose outcome is influenced by timely diagnosis and treatment. Endoscopy, CT, and MRI play a significant role in diagnosing this disease when other methods are unavailable or false negative. Surgical treatment saves lives, and enterotomy with calculus extraction, without gallbladder surgery, and fistula resolution in the same act is a justified and satisfactory approach.

**Conflict of interest:** None declared.

### **REFERENCES**

- Stinton LM, Shaffer EA. Epidemiology of gallbladder disease: cholelithiasis and cancer. Gut Liver. 2012;6(2):172–87.
  [DOI: 10.5009/gnl.2012.6.2.172] [PMID: 22570746]
- Turner AR, Sharma B, Mukherjee S. Gallstone Ileus. [Updated 2021 Sep 27]. In: StatPearls [Internet]. Treasure Island (FL): StatPearls Publishing; 2021 Jan-. Available from: https://www.ncbi.nlm.nih. gov/books/NBK430834/
- Tsang CF. A rare case of gallstone ileus-the unanswered question. J Surg Case Rep. 2021;2021(4):rjab164. [DOI: 10.1093/jscr/rjab164] Erratum in: J Surg Case Rep. 2021;2021(6):rjab250. [PMID: 33959256]
- Nuño-Guzmán CM, Marín-Contreras ME, Figueroa-Sánchez M, Corona JL. Gallstone ileus, clinical presentation, diagnostic and treatment approach. World J Gastrointest Surg. 2016;8(1):65–76. [DOI: 10.4240/wjgs.v8.i1.65] [PMID: 26843914]
- Mitrovic M, Stanisic N, Perisic Z, Lesevic I, Vasin D, Doklestic K. Emergency abdominal ultrasound as sufficient diagnostic modality in the diagnosis of biliary ileus. Sanamed. 2020;15(3):317–21. [DOI: 10.24125/sanamed.v15i3.476]

- Vera-Mansilla C, Sanchez-Gollarte A, Matias B, Mendoza-Moreno F, Díez-Alonso M, Garcia-Moreno Nisa F. Surgical treatment of gallstone lleus: less is more. Visc Med. 2022;38(1):72–7.
  [DOI: 10.1159/000518451] [PMID: 35291697]
- Halabi WJ, Kang CY, Ketana N, Lafaro KJ, Nguyen VQ, Stamos MJ, et al. Surgery for gallstone ileus: a nationwide comparison of trends and outcomes. Ann Surg. 2014;259(2):329–35. [DOI: 10.1097/SLA.0b013e31827eefed] [PMID: 23295322]
- Liisa C, Minna C, Hanna MC, Aina IC, Fuju C. Clinical and radiological diagnosis of gallstone ileus: a mini-review. Emerg Radiol. 2018;25(2):189–96.
  [DOI: 10.1007/s10140-017-1568-5] [PMID: 29147883]
- Ploneda-Valencia CF, Gallo-Morales M, Rinchon C, Navarro Muniz E, Bautista-Lopez CA, de la Cerda-Trujillo LF, et al. Gallstone ileus: an overview of the literature. Rev Gastroenterol Mex. 2017;82(3):248–54. [DOI: 10.1016/j.rgmx.2016.07.006] [PMID: 28433486]

**702** Detanac S. Dž. Et al.

- Tran A, Hoff C, Polireddy K, Neymotin A, Maddu K. Beyond acute cholecystitis-gallstone-related complications and what the emergency radiologist should know. Emerg Radiol. 2022;29(1):173–86. [DOI: 10.1007/s10140-021-01999-y] [PMID: 34787758]
- 11. Țanco M, Tofolean IT. A rare and unexpected case of intestinal obstruction-gallstone ileus. Ultrasound Med Biol. 2022;48(suppl 1):560. [DOI: 10.1016/j.ultrasmedbio.2022.04.171]
- Ferhatoglu M, Kartal A. Porcelain gallbladder: a case report. Sanamed.2019;14(1):79–81. [DOI: 10.24125/sanamed.v14i1.294]
- Lee BT, Mahamid A, Ahmad J, Tabrizian P. Cholecystoduodenal fistula resulting in gallstone ileus: A path paved by stone. Clin Case Rep. 2021;9(4):2479–80. [DOI: 10.1002/ccr3.3943] [PMID: 33936721]
- Gungor F, Atalay Y, Acar N, Gur EO, Kokulu I, Acar T, et al. Clinical outcome of gallstone ileus; a single-centre experience of case series and review of the literature. Acta Chir Belg. 2022;122(1):7– 14. [DOI: 10.1080/00015458.2020.1816673] [PMID: 32857668]

# Холецистодуоденална фистула и илеус изазван жучним каменом — дијагностика и хируршко лечење

Џемаил С. Детанац¹, Џенана Детанац¹, Крстина Доклестић².³, Џемил Бихорац¹, Сафет Муратовић¹

<sup>1</sup>Општа болница Нови Пазар, Нови Пазар, Србија;

<sup>2</sup>Универзитетски клинички центар Србије, Клиника за ургентну хирургију, Београд, Србија;

<sup>3</sup>Универзитет у Београду, Медицински факултет, Београд, Србија

#### САЖЕТАК

**Увод** Илеус изазван жучним каменом је парцијална или комплетна механичка опструкција црева настала као резултат опструкције цревног лумена, а најчешће настаје после миграције камена кроз холецистоентеричну фистулу.

Приказ болесника Приказујемо болесника са знацима билијарног илеуса после миграције камена кроз холецистодуоденалну фистулу у дуоденум са хематемезом као првим симптомом. Започето је конзервативно лечење, на које је болесник иницијално добро реаговао. Осмог дана од почетка болести дошло је до погоршања стања. На урађеној компјутеризованој томографији и магнетној резонанци абдомена

идентификовани су знаци Риглерове тријаде. Отвореном хируршком методом успешно је урађена ентеролитотомија. Постоперативни опоравак је био уредан, без забележених билијарних тегоба.

**Закључак** Физикални преглед, горња ендоскопија и радиолошке дијагностичке методе су комплементарне и неопходне у праћењу динамике кретања камена и одлучивању о томе када ће се извршити хируршки захват.

**Кључне речи:** илеус изазван жучним каменом; холецистодуоденална фистула; компјутеризована томографија; магнетна резонанца; хирургија