ORIGINAL ARTICLE / ОРИГИНАЛНИ РАД

Hybrid imaging of vascular graft infection by positron emission tomography with computed tomography using fluorine-18-labeled fluorodeoxyglucose: the Serbian National PET Center experience

Jelena Šaponjski¹, Dragana Šobić-Šaranović^{1,2}, Nebojša Petrović^{1,2}, Strahinja Odalović^{1,2}, Vera Artiko^{1,2}, Milica Stojiljković¹, Nevena Ranković¹, Miloš Veljković¹, Milica Vukićević³, Nikola Bogosavljević⁴, Danilo Jeremić⁴, Dušan Šaponjski⁵

¹Clinical Centre of Serbia, Center for Nuclear Medicine, Belgrade, Serbia;

²University of Belgrade, Faculty of Medicine, Belgrade, Serbia;

³Clinical Centre of Serbia, Cardiac Surgery Clinic, Belgrade, Serbia;

⁴Banjica Institute for Orthopedic Surgery, Belgrade, Serbia;

⁵Clinical Centre of Serbia, Center for Radiology and Magnetic Resonance, Belgrade, Serbia

SUMMARY

Introduction Positron emission tomography (PET) with computed tomography (CT) using fluorine-18-labeled fluorodeoxyglucose (¹⁸F-FDG PET/CT) is a hybrid diagnostic method based on the cell's glucose uptake detection, which correlates with the degree of disease activity. While other diagnostic procedures fail to evaluate functional tissue, ¹⁸F-FDG PET/CT can be helpful in discovering active disease in patients with vascular graft infection.

Methods This cohort retrospective study included 22 patients (17 male, five female; aged 61.7 ± 16.1) with suspected vascular graft infection. Blood analyses and CT were performed in all patients. Degree of glucose uptake was evaluated visually and semiquantitatively using maximal standardized uptake value (SUVmax). Findings were considered positive if focal fluoro-deoxyglucose (FDG) accumulation was greater in vascular graft projection than other parts of the blood vessel and liver.

Results The sighs of active disease were found in 19 patients (86%) (16 male, three female) at the level of implanted vascular grafts: six aortobifemoral (27%), four aortoiliac (18.2%), four of abdominal aorta (18.2%), two of thoracic aorta (9.1%), two femoral (9.1%), one femoropopliteal (4.5%) (SUVmax 7.9 \pm 2.4). Two patients were considered true and one false negative- due to antibiotic usage, which reduces FDG uptake. PET/CT helped in treatment alteration of 12 patients, seven (31.8%) started new medicament therapy, five (22.7%) had a surgical graft replacement. Overall sensitivity of this method is 95%, specificity 100%, positive predictive value 100%, negative predictive value 66.6%, accuracy 95.4%.

Conclusion ¹⁸F-FDG PET/CT is a useful diagnostic method in detection of active vascular graft infection with high diagnostic accuracy, which is important in avoiding unnecessary surgery and appropriate therapy planning.

Keywords: 18F-FDG PET/CT; SUVmax; vascular graft; infection

INTRODUCTION

Cardiovascular disease is the leading cause of death worldwide [1]. Endovascular interventions rarely end up with infection, but in cases of infected prosthetic vascular graft, morbidity and mortality are high [2].

Infection and inflammation of cardiovascular system can be clinically presented by numerous nonspecific symptoms, which make them even more difficult to be recognized. Right diagnosis is made based on blood tests, hemoculture, ultrasound, and computed tomography (CT) [3, 4]. The most common causes of an infection are bacteria *Staphylococcus aureus*, Methicillin-resistant *Staphylococcus aureus*, *Pseudomonas aeruginosa*, *Klebsiella* and *Enterococcus* [5, 6]. Medicament treatment implies elimination of an infective agent by various antibiotics (Tetracycline, Methicillin, Penicillin), but the treatment of choice for graft infections is surgical removal and graft replacement [7, 8], which is why an accurate diagnosis is important to avoid unnecessary surgery.

Nowadays, positron emission tomography (PET) with CT using fluorine-18-labeled fluorodeoxyglucose (¹⁸F-FDG PET/CT) is used to assess the sights of an increased metabolism of glucose, such as in neoplastic cells, which is why PET/ CT is mostly used in oncology [9, 10]. However, ¹⁸F-FDG PET/CT can identify the source of an infection or inflammation relying on its ability to recognize functional changes of the tissue, unlike radiologic modalities, which evaluate only morphology [11, 12]. Therefore, our aim was to evaluate the importance of ¹⁸F-FDG PET/CT in patients with suspected vascular graft infection, to detect the extent and degree of active disease.

March 1, 2019 **Revised • Ревизија:** March 7, 2019 **Accepted • Прихваћено:** April 16, 2019

Received • Примљено:

Online first: May 15, 2019

Correspondence to:

Jelena ŠAPONJSKI Center for nuclear medicine Clinical Centre of Serbia Višegradska 26 11000 Belgrade, Serbia **jelena.saponjski1@gmail.com**



Patients

In this cohort retrospective study were included 22 patients (17 male and five female; aged 61.7 ± 16.1) with persistent systemic manifestations (fever, weakness, chills, muscle pain), who were referred to ¹⁸F-FDG PET/CT examination, to National PET Center of Clinical Center of Serbia, in the period between September 2012 to June 2018, to confirm vascular graft infection. Biochemical blood analyses, hemocultutre and CT were performed in all patients. The criteria for inclusion in this study and indications for ¹⁸F-FDG PET/CT scan were as follows: suspicion of a recurrent cardiovascular infection based on positive hemoculture and blood analyses (elevated C-reactive protein, sedimentation) or fever of unknown origin in patients with positive medical history of graft implantation, as well as patients with follow up of at least six months. The criteria for exclusion were blood glucose level above 11 mmol/l, application of corticosteroid therapy, the existence of malignant disease and recent chemo/radiotherapy. All the patients gave their written consent to participate in the study which was conducted in accordance with the Declaration of Helsinki and approved by the Ethics Committee.

Fluorine-18 labeled fluorodeoxyglucose examination

A 64-slice hybrid PET/CT (Biograph, TruePoint64, Siemens Medical Solutions, Inc. USA) was used for scanning, which was initiated one hour after intravenous injection of ¹⁸F-FDG. Imaging was performed from the base of the skull to the mid tights, by non-contrast-enhanced low dose CT and PET. CT, PET, and fused PET/CT images were then demonstrated for interpretation on the workstation. Level of metabolic activity was analyzed visually and semiquantitatively using the maximal standardized uptake value (SUVmax), which was calculated according to the patient's weight and admitted radioactivity. ¹⁸F-FDG PET/CT findings were found to be positive in cases of focal glucose uptake that is higher in a projection of implanted vascular graft than the accumulation in other parts of the blood vessel and liver.

Findings of ¹⁸F- FDG PET/CT examination were compared to the bacterial culture results of an infected vascular graft from surgery, and results of clinical follow-up of at least six months.

Statistical analyses

The results were showed as mean \pm standard deviation (SD). The ¹⁸F-FDG PET/CT and CT diagnostic values were calculated by specificity, sensitivity, positive predictive value, negative predictive value and accuracy.

RESULTS

The sights of pathological ¹⁸F-FDG uptake were found in 19 out of 22 patients (86.4%) (16 male and three female),

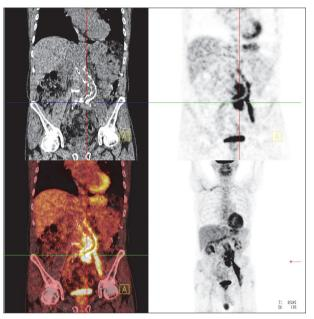

Figure 1. Coronal plane of unenhanced low dose CT, PET, fused PET/ CT and maximal intensity projection. Focally increased uptake of FDG is showed in a projection of soft tissue lesions along vascular graft of abdominal aorta (SUVmax 9.3).

CT – computed tomography; PET – positron emission tomography; FDG – positron emission tomography; SUVmax – maximal standardized uptake value

which were considered true positive. Increased glucose metabolism was showed in a projection of implanted vascular grafts: six aortobifemoral (27%), four aortoiliac (18.2%), four of abdominal aorta (18.2%) (Figure 1), two of thoracic aorta (9.1%), two femoral (9.1%) and 1 femoropopliteal (4.5%) (Figure 2). Mean SUVmax values of an active disease were 7.9 + 2.4 (Table 1). Out of 19 true positive patients, 13 (68.4%) had manifested symptoms such as fever, swelling, weakness and pain of an affected limb and 11 (57.9%) had leukocytosis and elevated C-reactive protein.

Out of three negative patients, two were considered true negative and one was false negative – due to antibiotic usage in a period of examination, which reduces ¹⁸F-FDG uptake.

¹⁸F-FDG PET/CT helped in treatment alteration of 12 patients, seven (31.8%) started a new medicament therapy (antibiotic) and five (22.7%) had a surgical graft replacement during which an infective agent was proved (*Staphylococcus species*), while seven patients remained on the same therapy as the disease was still active on PET/CT (Table 2).

Four patients (three men and one woman) had a control ¹⁸F-FDG PET/CT in order to evaluate therapy response. Recurrent disease was found in one patient after the antibiotic interruption.

CT failed to detect graft infection in 14 patients (63.3%). In eight patients the results correlated to ¹⁸F-FDG PET/CT, five were true positive and three were true negative. Calculated sensitivity of CT is very low (26.3%), with higher specificity (66.7%). However, overall sensitivity of ¹⁸F-FDG PET/CT is 95%, specificity 100%, positive predictive value 100%, negative predictive value 66.6%, accuracy 95.4%.

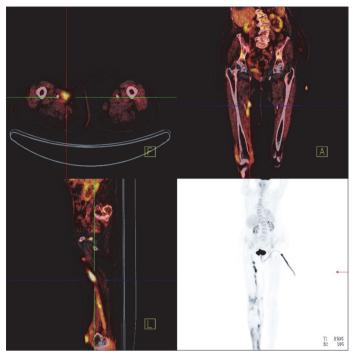

Figure 2. Transversal, coronal, and sagittal plane of FDG PET/CT and maximal intensity projection. Focally increased accumulation of FDG is showed in a projection of right femoropopliteal vascular graft (SUVmax 6.1).

FDG – positron emission tomography; PET – positron emission tomography; CT – computed tomography; SUVmax – maximal standardized uptake value

DISCUSSION

Mortality of vascular graft infection has high rates, which is why the appropriate diagnosis is a priority, especially when infection is asymptomatic. Because of the high glucose uptake of inflammatory cells, ¹⁸F-FDG PET/CT is an appropriate tool to use in detecting suspected inflammation and infection [13].

Diagnostic tool of choice in a progressive vascular graft infection is CT; however, the frequency of false negative results is relatively high, which is why ¹⁸F-FDG PET/CT was introduced as an alternative modality for infectious lesions [14]. In our study, 63.6% of findings were false negative on CT, in comparison to one false negative on ¹⁸F-FDG PET/CT. This can be explained by the fact that both sensitivity and specificity of CT decrease in chronic infection [4, 15].

False-negative finding in one patient was a result of antibiotic therapy used in a period of PET/CT examination. In the study of Guenther et al. [16], one patient was also considered false negative for the same reason. Antibiotics reduce inflammation and accumulation of radiopharmaceutical, which can undermine the diagnostic accuracy. In addition, subacute and low-grade infections may also be problematic to interpret, which is why it is important to take all into account – clinical, biochemical and diagnostic findings in the final conclusion [17].

The results of our study show high sensitivity (95%) and specificity (100%) of ¹⁸F-FDG PET/CT in detection of vascular graft infection, similar to those in the paper of Keidar et al. [18], who reported sensitivity of 93% and specificity of 91%, as well in other papers [19, 20]. How-

Table 1. Average values of SUVmax based on PET/CT finding

Parameters	True positive	True negative	False negative
n (%)	19 (86.4%)	2 (9.1%)	1 (4.5%)
SUVmax + SD	7.92 + 2.40	1.1 + 0.2	1.9

 ${\small SUVmax-maximal standardized uptake value; PET-positron emission tomography; CT-computed tomography}$

 Table 2. Number of patients who received a new treatment or prolonged with the same therapy after 18F-FDG PET/CT examination

Parameters	Antibiotics	Surgery	Total
New treatment	7	5	12
No change in treatment	7	0	7
Total	14	5	19

¹⁸F-FDG PET/CT – fluorine-18-labeled fluorodeoxyglucose

ever, specificity may vary, which can be explained by physiological uptake in postoperative inflammation, healing tissue or chronic inflammatory reactions induced by the graft [15, 16, 21]. ¹⁸F-FDG PET/CT had better diagnostic performance than CT in this study, similar to the results of other studies [4, 22].

One of this study's exclusion criteria was high glucose level, over 11 mmol/L. However, a study by Rabkin et al. [23], proved that hyperglycemia might reduce the sensitivity of ¹⁸F-FDG PET/CT but in cases of malignancy, while in those with infection/inflammation no meaningful impact on the false negative results was found.

Symptoms and elevation of inflammatory parameters do not have to be presented in all of the patients with an infected vascular graft. In this study, out of 86.4% positive patients on ¹⁸F-FDG PET/CT, 57.9% had leukocytosis and elevated C-reactive protein. In a study by Wassélius et al. [24], was reported normal CRP, or discretely elevated, in 13 out of 15 patients and vascular graft infection was confirmed in only one patient.

In our study, ¹⁸F-FDG PET/CT helped in treatment alteration of 63.2% of the patients, which is why it is considered to be a helpful tool in avoiding unnecessary surgery and it contributes to the optimal treatment [15, 25].

CONCLUSION

According to our results, ¹⁸F-FDG PET/CT is a useful diagnostic method in the detection of active vascular graft infection with high diagnostic accuracy. Because of its ability to evaluate morphology and functional tissue using SUVmax, ¹⁸F-FDG PET/CT gives an objective assessment of sights and level of the disease activity, which is why it is proved to be superior to CT. It contributes to avoiding unnecessary surgery, appropriate therapy planning and in the assessment

REFERENCES

- Pashneh-Tala S, MacNeil S, Claeyssens F. The Tissue-Engineered Vascular Graft-Past, Present, and Future. Tissue Eng Part B Rev. 2015; 22(1):68–100.
- 2. Hasse B, Husmann L, Zinkernagel A, Weber R, Lachat M, Mayer D. Vascular graft infections. Swiss Med Wkly. 2013; 143:w13754.
- Kilic A, Arnaoutakis DJ, Reifsnyder T, Black JH, Abularrage CJ, Perler BA, et al. Management of infected vascular grafts. Vasc Med. 2016; 21(1):53–60.
- Legout L, D'Elia PV, Sarraz-Bournet B, Haulon S, Meybeck A, Senneville E, et al. Diagnosis and management of prosthetic vascular graft infections. Med Mal Infect. 2012; 42(3):102–9.
- Varino Sousa J, Antunes L, Mendes C, Marinho A, Gonçalves A, Gonçalves O, et al. Prosthetic vascular graft infections: A center experience. Angiologia e Cirurgia Vascular. 2014; 10(2):52–7.
- 6. Russu E, Muresun A, Grigorescu B. Vascular graft infection management. Manag Health. 2011; 15(3):16–9.
- Szilagyi DE, Smith RF, Elliott JP, Vrandecic MP. Infection in arterial reconstruction with synthetic grafts. Ann Surg. 1972; 176(3):321– 33.
- Erb S, Sidler JA, Elzi L, Gurke L, Battegay M, Widmer AF, et al. Surgical and Antimicrobial Treatment of Prosthetic Vascular Graft Infections at Different Surgical Sites: A Retrospective Study of Treatment Outcomes. PloS One. 2014; 9(11):e112947.
- 9. Almuhaideb A, Papathanasiou N, Bomanji J. 18F-FDG PET/CT imaging in oncology. Ann Saudi Med. 2011; 31(1):3–13.
- Pinilla I, Rodríguez-Vigil B, Gómez-León N. Integrated FDG PET/ CT: Utility and Applications in Clinical Oncology. Clin Med Oncol. 2008; 2:181–98.
- Lebech AM, Gaardsting A, Loft A, Graff J, Markova E, Bertelsen AK, et al. Whole-Body 18F-FDG PET/CT Is Superior to CT as First-Line Diagnostic Imaging in Patients Referred with Serious Nonspecific Symptoms or Signs of Cancer: A Randomized Prospective Study of 200 Patients. J Nucl Med. 2017; 58(7):1058–64.
- 12. Vaidyanathan S, Patel CN, Scarsbrook AF, Chowdhury FU. FDG PET/CT in infection and inflammation--current and emerging clinical applications. Clin Radiol. 2015; 70(7):787–800.
- Stádler P, Bilohlávek O, Spacek M, Michálek P. Diagnosis of vascular prosthesis infection with FDG-PET/CT. J Vasc Surg. 2004; 40(6):1246–7.
- 14. Saleem BR, Pol RA, Slart RH, Reijnen MM, Zeebregts CJ. 18F-Fluorodeoxyglucose positron emission tomography/CT

of therapy effectiveness. However, ¹⁸F-FDG PET/CT had a limited role in the detection of active vascular graft infection in the patient treated with antibiotics.

Conflict of interest: None declared.

scanning in diagnosing vascular prosthetic graft infection. Biomed Res Int. 2014; 2014:471971.

- Tayama E, Hori H, Ueda T, Kono T, Imasaka K, Harada T, et al. Usefulness of 18F-FDG-PET/CT in aortic graft infection: two cases. J Cardiothorac Surg. 2014; 9:42.
- Guenther SP, Cyran CC, Rominger A, Saam T, Kazmierzcak PM, Bagaev E, et al. The relevance of 18F-fluorodeoxyglucose positron emission tomography/computed tomography imaging in diagnosing prosthetic graft infections post cardiac and proximal thoracic aortic surgery. Interact Cardiovasc Thorac Surg. 2015; 21(4):450–8.
- Tegler G, Sörensen J, Björck M, Savitcheva I, Wanhainen A. Detection of aortic graft infection by 18-fluorodeoxyglucose positron emission tomography combined with computed tomography. J Vasc Surg. 2007; 45(4):828–30.
- Keidar Z, Engel A, Hoffman A, Israel O, Nitecki S. Prosthetic vascular graft infection: the role of 18F-FDG PET/CT. J Nucl Med. 2007; 48(8):1230–6.
- Sah BR, Husmann L, Mayer D, Scherrer A, Rancic Z, Puippe G, et al. Diagnostic performance of 18F-FDG-PET/CT in vascular graft infections. Eur J Vasc Endovasc Surg. 2015; 49(4):455–64.
- Šaponjski J, Šobić-Šaranović D, Odalović S, Stojiljković M, Pantović J, Petrović N, et al. The detection of endocarditis, post implantation grafts, arteritis and other related disorders by 18F-FDG PET/CT. Hell J Nucl Med. 2017; 20 Suppl:37–44.
- 21. Keidar Z, Nitecki S. FDG-PET for the detection of infected vascular grafts. Q J Nucl Med Mol Imaging. 2009; 53(1):35–40.
- Bruggink JLM, Glaudemans AWJM, Saleem BR, Meerwaldt R, Alkefaji H, Prins TR, et al. Accuracy of FDG-PETeCT in the Diagnostic Work-up of Vascular Prosthetic Graft Infection. Eur J Vasc Endovasc Surg. 2010; 40(3):348–54.
- Rabkin Z, Israel O, Keidar Z. Do hyperglycemia and diabetes affect the incidence of false-negative 18F-FDG PET/CT studies in patients evaluated for infection or inflammation and cancer? A Comparative analysis. J Nucl Med. 2010; 51(7):1015–20.
- Wassélius J, Malmstedt J, Kalin B, Larsson S, Sundin A, Hedin U, et al. High 18F-FDG Uptake in synthetic aortic vascular grafts on PET/ CT in symptomatic and asymptomatic patients. J Nucl Med. 2008; 49(10):1601–5.
- 25. Shahani L. Vascular graft infections and role of PET/CT in patients with persistent bacteraemia. BMJ Case Rep. 2015; 2015.

Хибридни имиџинг инфекције васкуларног графта помоћу позитронске емисионе томографије са компјутеризованом томографијом коришћењем флуор-18- обележене флуордеоксиглукозе: искуство Националног ПЕТ центра Србије

Јелена Шапоњски¹, Драгана Шобић-Шарановић^{1,2}, Небојша Петровић^{1,2}, Страхиња Одаловић^{1,2}, Вера Артико^{1,2}, Милица Стојиљковић¹, Невена Ранковић¹, Милош Вељковић¹, Милица Вукићевић³, Никола Богосављевић⁴, Данило Јеремић⁴, Душан Шапоњски⁵

¹Клинички центар Србије, Центар за нуклеарну медицину, Београд, Србија;

³Клинички центар Србије, Кардиохируршка клиника, Београд, Србија;

5Клинички центар Србије, Центар за радиологију и магнетну резонанцу, Београд, Србија

САЖЕТАК

Увод Позитронска емисиона томографија (ПЕТ) са комјутеризованом томографијом (КТ) уз коришћење флуор-18-обележене флуордеоксиглукозе (¹⁸Ф-ФДГ ПЕТ/КТ) јесте хибридна дијагностичка метода базирана на детекцији ћелијског накупљања глукозе, који корелира са степеном активности болести. Док друге дијагностичке методе немају могућност процене функције ткива, ¹⁸Ф-ФДГ ПЕТ/КТ може бити од велике помоћи у откривању активне болести код болесника са инфекцијом васкуларног графта.

Методе У овој кохортној ретроспективној студији је било укључено 22 болесника (17 мушкараца, пет жена; година старости 61,7 ± 16,1) са суспектном инфекцијом васкуларног графта. Анализе крви и КТ су урађени свим болесницима. Степен преузимања глукозе је процењен визуелно и семиквантитативно коришћењем максималне стандардизоване вредности уноса (МСВ *max*.). Налази су сматрани позитивним уколико је фокално појачано накупљање флуородеоксиглукозе (ФДГ) било интензивније у нивоу васкуларног графта него у другим деловима крвног суда и јетри. Резултати Активна болест је уочена код 19 болесника (86%) у нивоу уграђеног васкуларног графта (16 мушкараца, три жене): шест аортобифеморалних (27%), четири аортоилијачна (18,2%), четири абдоминална (18,2%) и два са торакалном аортом (9,1%), два феморална (9,1%) и један феморопоплитеални (4,5%) (МСВ *тах.* 7,9 ± 2,4). Два болесника су сматрана стварно и један лажно негативним – услед коришћења антибиотика који смањују накупљање ФДГ. ПЕТ/ КТ је допринела даљем лечењу 12 болесника. Код њих седам (31,8%) започета је медикаментна терапија, а код пет (22,7%) хируршка замена графта. Свеукупна сензитивност ове методе је 95%, специфичност 100%, позитивна предиктивна вредност 100%, негативна предиктивна вредност 66,6%, тачност 95,4%.

Закључак ¹⁸Ф-ФДГ ПЕТ/КТ је корисна метода у детекцији инфекције васкуларног графта са високом дијагностичком тачношћу, што је битно за избегавање непотребних операција и планирање одговарајуће терапије.

Кључне речи: ¹⁸Ф-ФДГ ПЕТ/КТ; МСВ *max.*; васкуларни графт; инфекција

²Универзитет у Београду, Медицински факултет, Београд, Србија;

⁴Институт за ортопедску хирургију "Бањица", Београд, Србија;